World Journal of *Cardiology*

World J Cardiol 2017 June 26; 9(6): 470-561





Published by Baishideng Publishing Group Inc

World Journal of Cardiology

Contents

Monthly Volume 9 Number 6 June 26, 2017

REVIEW

- 470 Cardiac damage in athlete's heart: When the "supernormal" heart fails!
 Carbone A, D'Andrea A, Riegler L, Scarafile R, Pezzullo E, Martone F, America R, Liccardo B, Galderisi M, Bossone E, Calabrò R
- 481 Assessment of aortic valve disease a clinician oriented review *Mărgulescu AD*
- 496 Atrial tachyarrhythmia in adult congenital heart disease Karbassi A, Nair K, Harris L, Wald RM, Roche SL
- 508 Influence of cardiac nerve status on cardiovascular regulation and cardioprotection *Kingma JG, Simard D, Rouleau JR*

MINIREVIEWS

521 Management of ventricular tachycardia storm in patients with structural heart disease Muser D, Santangeli P, Liang JJ

531 Wearable cardioverter defibrillator: Bridge or alternative to implantation? Barraud J, Cautela J, Orabona M, Pinto J, Missenard O, Laine M, Thuny F, Paganelli F, Bonello L, Peyrol M

ORIGINAL ARTICLE

Clinical Trials Study

539 Catheter ablation of atrial fibrillation facilitated by preprocedural three-dimensional transesophageal echocardiography: Long-term outcome *Kettering K, Gramley F, von Bardeleben S*

Observational Study

547 Entirely subcutaneous defibrillator and complex congenital heart disease: Data on long-term clinical follow-up

Ferrero P, Ali H, Barman P, Foresti S, Lupo P, D'Elia E, Cappato R, Stuart AG

SYSTEMATIC REVIEWS

553 Interferon related pericarditis: Review Nishio K, Arase T, Tada H, Tachibana H



Contents

CASE REPORT

558 Inadvertent cardiac phlebography Aznaouridis K, Masoura C, Kastellanos S, Alahmar A



| Contents | Vo | <i>World Journal of Cardiology</i> Jume 9 Number 6 June 26, 2017 | | |
|---|--|--|--|--|
| ABOUT COVER | Editorial Board Member of <i>World Journal of Cardiology</i> , Dr. Joaquin De MD, PhD, Professor, Staff Physician, Surgeon, Angiology and Vascular Su Department, Hospital Universitario Getafe, 28905 Madrid, Spain | | | |
| AIM AND SCOPE | is a peer-reviewed open access journal that diagnostic and therapeutic skills of clinician WJC covers topics concerning arrhyth hypertension, prevention and epidemiolo cardiac imaging, pediatrics, nursing, and I be given to articles concerning diagnosis following aspects are covered: Clinical d diagnosis, imaging tests, pathological d immunological diagnosis, genetic diagno diagnosis; and comprehensive therapy, dr treatment, minimally invasive therapy, and re We encourage authors to submit their r | mia, heart failure, vascular disease, stroke, ogy, dyslipidemia and metabolic disorders, nealth promotion. Priority publication will and treatment of cardiology diseases. The iagnosis, laboratory diagnosis, differential iagnosis, molecular biological diagnosis, osis, functional diagnostics, and physical ug therapy, surgical therapy, interventional obot-assisted therapy. nanuscripts to <i>WJC</i> . We will give priority to national and international foundations and | | |
| INDEXING/ABSTRACTING | <i>World Journal of Cardiology</i> is now indexed in Science), PubMed, and PubMed Central. | Emerging Sources Citation Index (Web of | | |
| | | | | |
| FLYLEAF I-IV | Editorial Board | | | |
| EDITORS FOR Respon Respon | sible Assistant Editor: Xiang Li Respon | ssible Science Editor: Fang-Fang Ji 19 Editorial Office Director: Jin-Lei Wang | | |
| EDITORS FOR Respon Respon | sible Assistant Editor: Xiang Li Respon sible Electronic Editor: Dan Li Proofin | 0 00 | | |
| EDITORS FOR Respon Respon THIS ISSUE Proofin; | sible Assistant Editor: Xiang Li Respon sible Electronic Editor: Dan Li Proofin g Editor-in-Chief: Lian-Sheng Ma | g Editorial Office Director: Jin-Lei Wang PUBLICATION DATE June 26, 2017 | | |
| EDITORS FOR Respon THIS ISSUE NAME OF JOURNAL World Journal of Cardiology ISSN ISSN 1949-8462 (online) | sible Assistant Editor: Xiang Li Respon sible Electronic Editor: Dan Li Proofin g Editor-in-Chief: Lian-Sheng Ma sity of California, Irvine, CA 92629, United States EDITORIAL BOARD MEMBERS All editorial board members resources online at http:// www.wjgnet.com/1949-8462/editorialboard.htm | g Editorial Office Director: Jin-Lei Wang PUBLICATION DATE June 26, 2017 COPYRIGHT © 2017 Baishideng Publishing Group Inc. Articles published by this Open-Access journal are distributed | | |
| EDITORS FOR Respon THIS ISSUE NAME OF JOURNAL World Journal of Cardiology ISSN ISSN 1949-8462 (online) LAUNCH DATE December 31, 2009 | sible Assistant Editor: Xiang Li Respon sible Electronic Editor: Dan Li Proofin g Editor-in-Chief: Lian-Sheng Ma sity of California, Irvine, CA 92629, United States EDITORIAL BOARD MEMBERS All editorial board members resources online at http:// www.wignet.com/1949-8462/editorialboard.htm EDITORIAL OFFICE Xiu-Xia Song, Director World Journal of Cardiology | g Editorial Office Director: Jin-Lei Wang PUBLICATION DATE June 26, 2017 COPYRIGHT © 2017 Baishideng Publishing Group Inc. Articles published by this Open-Access journal are distributed under the terms of the Creative Commons Attribution Non-commercial License, which permits use, distribution, and reproduction in any medium, provided the original | | |
| EDITORS FOR Respon Respon Proofin; NAME OF JOURNAL World Journal of Cardiology ISSN ISSN 1949-8462 (online) LAUNCH DATE December 31, 2009 FREQUENCY | sible Assistant Editor: Xiang Li Respon sible Electronic Editor: Dan Li Proofin g Editor-in-Chief: Lian-Sheng Ma sity of California, Irvine, CA 92629, United States EDITORIAL BOARD MEMBERS All editorial board members resources online at http:// www.wignet.com/1949-8462/editorialboard.htm EDITORIAL OFFICE Xiu-Xia Song, Director World Journal of Cardiology Baishideng Publishing Group Inc 7901 Stoneridege Drive, Suite 501, Pleasanton, CA 94588, USA Telephone: +1-925-2238242 | g Editorial Office Director: Jin-Lei Wang PUBLICATION DATE June 26, 2017 COPYRIGHT © 2017 Baishideng Publishing Group Inc. Articles published by this Open-Access journal are distributed under the terms of the Creative Commons Attribution Non-commercial License, which permits use, distribution, and reproduction in any medium, provided the original | | |
| EDITORS FOR Respon THIS ISSUE Proofing NAME OF JOURNAL World Journal of Cardiology ISSN ISSN 1949-8462 (online) LAUNCH DATE December 31, 2009 FREQUENCY Monthly EDITORS-IN-CHIEF Jian-Jun Li, MD, PhD, Professor, Center for Coronary Artery Disease, Fu Wai Cardiovascular Hospital, Chinese Academy of Medical Science, Beijing 100037, China Giuseppe De Luca, PhD, Assistant Professor, De- | sible Assistant Editor: Xiang Li Respon sible Electronic Editor: Dan Li Proofin g Editor-in-Chief: Lian-Sheng Ma sity of California, Irvine, CA 92629, United States EDITORIAL BOARD MEMBERS All editorial board members resources online at http:// www.wjgnet.com/1949-8462/editorialboard.htm EDITORIAL OFFICE Xiu-Xia Song, Director World Journal of Cardiology Baishideng Publishing Group Inc 7001 Stoneridge Drive, Suite 501, Pleasanton, CA 94588, USA Telephone: +1-925-2238242 Fax: +1-925-2238243 E-mail: editorialoffice@wjgnet.com Help Desk: http://www.fopublishing.com/helpdesk http://www.wjgnet.com PUBLISHER Baishideng Publishing Group Inc 7901 Stoneridge Drive, Suite 501, | g Editorial Office Director: Jin-Lei Wang PUBLICATION DATE June 26, 2017 COPYRIGHT © 2017 Baishideng Publishing Group Inc. Articles published by this Open-Access journal are distributed under the terms of the Creative Commons Attribution Non-commercial License, which permits use, distribution, and reproduction in any medium, provided the original work is properly cited, the use is non commercial and is otherwise in compliance with the license. SPECIAL STATEMENT All articles published in journals owned by the Baishideng Publishing Group (BPG) represent the views and opinions of their authors, and not the views, opinions or policies of the BPG, except where otherwise explicitly indicated. | | |
| EDITORS FOR Respon THIS ISSUE Proofing NAME OF JOURNAL World Journal of Cardiology ISSN ISSN 1949-8462 (online) LAUNCH DATE December 31, 2009 FREQUENCY Monthly EDITORS-IN-CHIEF Jian-Jun Li, MD, PhD, Professor, Center for Coronary Artery Disease, Fu Wai Cardiovascular Hospital, Chinese Academy of Medical Science, Beijing 100037, China | sible Assistant Editor: Xiang Li Respon sible Electronic Editor: Dan Li Proofin g Editor-in-Chief: Lian-Sheng Ma sity of California, Irvine, CA 92629, United States EDITORIAL BOARD MEMBERS All editorial board members resources online at http:// www.wignet.com/1949-8462/editorialboard.htm EDITORIAL OFFICE Xiu-Xia Song, Director World Journal of Cardiology Baishideng Publishing Group Inc 7901 Stoneridge Drive, Suite 501, Pleasanton, CA 94588, USA Telephone: +1-925-2238243 E-mail: editorialoffice@wignet.com Help Desk: http://www.fopublishing.com/helpdesk http://www.wignet.com PUBLISHER Baishideng Publishing Group Inc | g Editorial Office Director: Jin-Lei Wang PUBLICATION DATE June 26, 2017 COPYRIGHT © 2017 Baishideng Publishing Group Inc. Articles published by this Open-Access journal are distributed under the terms of the Creative Commons Attribution Non-commercial License, which permits use, distribution, and reproduction in any medium, provided the original work is properly cited, the use is non commercial and is otherwise in compliance with the license. SPECIAL STATEMENT All articles published in journals owned by the Baishideng Publishing Group (BPG) represent the views and opinions of their authors, and not the views, opinions or policies of the BPG, except where otherwise explicitly | | |





Submit a Manuscript: http://www.f6publishing.com

DOI: 10.4330/wjc.v9.i6.539

Clinical Trials Study

World J Cardiol 2017 June 26; 9(6): 539-546

ISSN 1949-8462 (online)

ORIGINAL ARTICLE

Catheter ablation of atrial fibrillation facilitated by preprocedural three-dimensional transesophageal echocardiography: Long-term outcome

Klaus Kettering, Felix Gramley, Stephan von Bardeleben

Klaus Kettering, Department of Cardiology, University of Frankfurt, 60590 Frankfurt, Germany

Felix Gramley, HPK Heidelberger Praxisklinik für Innere Medizin, Kardiologie und Pneumologie, 69115 Heidelberg, Germany

Stephan von Bardeleben, Department of Cardiology, University of Mainz, 55131 Mainz, Germany

Author contributions: All authors have contributed significantly to this manuscript; they have made substantial contributions to the design of the study, to the acquisition of data and to the interpretation of the results; they have revised the manuscript critically for its scientific content; all authors have approved the final version of the manuscript; Kettering K and Gramley F contributed equally to this study.

Institutional review board statement: The study was compatible with the regulations issued by the reponsible University Review Board. No formal approval was required due to the retrospective charcater of the analysis.

Informed consent statement: All patients (or their legal guardians) gave informed consent prior to the ablation procedures.

Conflict-of-interest statement: The authors declare that they have no conflict of interest.

Data sharing statement: No additional data are available.

Open-Access: This article is an open-access article which was selected by an in-house editor and fully peer-reviewed by external reviewers. It is distributed in accordance with the Creative Commons Attribution Non Commercial (CC BY-NC 4.0) license, which permits others to distribute, remix, adapt, build upon this work non-commercially, and license their derivative works on different terms, provided the original work is properly cited and the use is non-commercial. See: http://creativecommons.org/ licenses/by-nc/4.0/

Manuscript source: Invited manuscript

Correspondence to: Klaus Kettering, MD, Department of

Cardiology, University of Frankfurt, Theodor-Stern-Kai 7, 60590 Frankfurt, Germany. klaus.kettering@t-online.de Telephone: +49-69-63017273 Fax: +49-69-63016457

Received: August 28, 2016 Peer-review started: August 30, 2016 First decision: October 8, 2016 Revised: March 12, 2017 Accepted: April 18, 2017 Article in press: April 20, 2017 Published online: June 26, 2017

Abstract

AIM

To evaluate the long-term outcome of catheter ablation of atrial fibrillation (AF) facilitated by preprocedural threedimensional (3-D) transesophageal echocardiography.

METHODS

In 50 patients, 3D transesophageal echocardiography (3D TEE) was performed immediately prior to an ablation procedure (paroxysmal AF: 30 patients, persistent AF: 20 patients). The images were available throughout the ablation procedure. Two different ablation strategies were used. In most of the patients with paroxysmal AF, the cryoablation technique was used (Arctic Front Balloon, CryoCath Technologies/Medtronic; group A2). In the other patients, a circumferential pulmonary vein ablation was performed using the CARTO system [Biosense Webster; group A1 (paroxysmal AF), group B (persistent AF)]. Success rates and complication rates were analysed at 4-year follow-up.

RESULTS

A 3D TEE could be performed successfully in all patients prior to the ablation procedure and all four pulmonary



vein ostia could be evaluated in 84% of patients. The image quality was excellent in the majority of patients and several variations of the pulmonary vein anatomy could be visualized precisely (*e.g.*, common pulmonary vein ostia, accessory pulmonary veins, varying diameter of the left atrial appendage and its distance to the left superior pulmonary vein). All ablation procedures could be performed as planned and almost all pulmonary veins could be isolated successfully. At 48-mo follow-up, 68.0% of all patients were free from an arrhythmia recurrence (group A1: 72.7%, group A2: 73.7%, group B: 60.0%). There were no major complications.

CONCLUSION

3D TEE provides an excellent overview over the left atrial anatomy prior to AF ablation procedures and these procedures are associated with a favourable long-term outcome.

Key words: Pulmonary veins; Catheter ablation; Atrial fibrillation; Transesophageal echocardiography; Threedimensional echocardiography

© **The Author(s) 2017.** Published by Baishideng Publishing Group Inc. All rights reserved.

Core tip: Three-dimensional (3-D) transesophageal echocardiography has been shown to be a useful tool for analysing the individual left atrial morphology prior to an ablation procedure. The aim of this study was to evaluate whether favourable long-term results can be obtained by catheter ablation of atrial fibrillation after prior pulmonary vein imaging using 3-D transesophageal echocardiography. In 50 patients, 3-D transesophageal echocardiography was performed immediately prior to an ablation procedure. The image quality was excellent in the majority of patients and several variations of the pulmonary vein anatomy could be visualized precisely. At 48-mo follow-up, 68.0% of all patients were free from an arrhythmia recurrence.

Kettering K, Gramley F, von Bardeleben S. Catheter ablation of atrial fibrillation facilitated by preprocedural three-dimensional transesophageal echocardiography: Long-term outcome. *World J Cardiol* 2017; 9(6): 539-546 Available from: URL: http://www.wjgnet.com/1949-8462/full/v9/i6/539.htm DOI: http://dx.doi.org/10.4330/wjc.v9.i6.539

INTRODUCTION

Catheter ablation is an important therapeutic option in patients with symptomatic atrial fibrillation $(AF)^{[1-21]}$. However, these procedures can be quite challenging because of the variability of the individual left atrial anatomy.

Magnetic resonance imaging (MRI) or multi-detector spiral computed tomography (MDCT) are frequently used prior to an ablation procedure. These threedimensional (3D) imaging systems provide insights into the morphology of the left atrium (LA). Obviously, the precise knowledge of the left atrial anatomy facilitates the ablation procedures and enhances the saftey of these interventions. However, these imaging techniques are associated with significant limitations [*e.g.*, radiation exposure (MDCT), impaired image quality in patients suffering from AF with fast AV-nodal conduction (especially MRI) and additional costs]. Threedimensional transesophageal echocardiography (3D TEE) provides excellent insights into the left atrial anatomy of individual patients and is free from most of the difficulties associated with MRI or MDCT^[22-26]. It has been shown to be associated with a favourable short-term outcome after catheter ablation of $AF^{[27]}$.

The target of this study was to analyse the longterm outcome of AF ablation procedures facilitated by preprocedural 3D TEE with regard to success rates and complication rates.

MATERIALS AND METHODS

Patient population

A total of 50 patients [35 men, 15 women; mean age 60.8 years (SD \pm 9.2 years)] were enrolled in this study. All of them underwent 3D transesophageal echocardiography immediately before the ablation procedure, so that a 3D TEE reconstruction of the left atrium and the pulmonary veins (PVs) could be generated.

Catheter ablation was performed for paroxysmal AF in 30 patients and for persistent AF in 20 patients. All patients were highly symptomatic and at least one failed attempt of an antiarrhythmic drug therapy was a prerequisite for being accepted for catheter ablation. Table 1 summarizes clinical characteristics of the patients enrolled in our study. For all patients, this was the first AF ablation procedure.

The ablation procedures were performed at our University Hospital Center between October 2007 and May 2011.

Inclusion criteria were: (1) documented episodes of recurrent AF (\geq 30 s); (2) severe symptoms despite antiarrhythmic drug therapy (including beta-blockers) or prior attemps of electrical cardioversion; (3) ability and willingness to give informed consent; and (4) age between 18 and 85 years. Patients were not accepted for catheter ablation if one of the following conditions was present: Severe valvular heart disease or any other concomitant cardiac disease requiring surgery, severely impaired left ventricular function (left ventricular ejection fraction < 20%), left atrial diameter > 65 mm (parasternal long-axis view), left atrial thrombus, hyperthyroidism, severe renal insufficiency (creatinine \geq 3 mg/dL) or another severe concomitant illness.

Cardiac imaging

In all patients, a 3D TEE was performed immediately before the ablation procedure (X7-2t, 7 MHz/IE 33;



| Table 1 Clinical data | | | | | |
|---|--------------|--------------|--------------|--------------|------|
| | Group A | Group A1 | Group A2 | Group B | Р |
| Patients | 30 | 11 | 19 | 20 | 0.07 |
| Men:Women | 18:12 | 5:6 | 13:6 | 17:3 | |
| Age (yr), mean (SD) | 60.0 (9.7) | 61.6 (8.0) | 59.1 (10.7) | 62.1 (8.4) | 0.57 |
| Cardiac disease | | | | | 0.05 |
| None | 13 | 8 | 5 | 2 | |
| CAD | 3 | 1 | 2 | 9 | |
| DCM | 0 | 0 | 0 | 1 | |
| Valvular heart disease ¹ | 5 | 1 | 4 | 5 | |
| Arterial hypertension | 9 | 1 | 8 | 2 | |
| Other | 0 | 0 | 0 | 1 | |
| Previous cardiac surgery | 1 | 0 | 1 | 0 | 0.43 |
| Left ventricular ejection fraction, mean (SD) | 58.0% (5.8%) | 59.1% (7.4%) | 57.4% (4.8%) | 52.6% (9.9%) | 0.06 |
| Antiarrhythmic drug therapy prior to the ablation procedure | | | | | 0.68 |
| Class I c (e.g., flecainide, propafenone) | 1 | 0 | 1 | 2 | |
| Class III (e.g., amiodarone, sotalol) | 5 | 0 | 5 | 2 | |
| Beta-blocker in combination with a class I c or class III antiarrhythmic drug | 16/7 | 7/3 | 9/4 | 3/7 | |
| Beta-blocker | 1 | 1 | 0 | 6 | |
| Digitalis | 0 | 0 | 0 | 0 | |
| Other | 0 | 0 | 0 | 0 | |

¹Not requiring surgery. CAD: Coronary artery disease; DCM: Dilated cardiomyopathy (left ventricular ejection fraction < 40%).

Philips Healthcare, Best, the Netherlands). The images were available throughout the ablation procedures. They were displayed in a synchronised way with the geometry created with the 3D mappig system (if available).

The echocardiographic examination was performed extensively to acquire all relevant information about the left/right atrium, all cardiac valves, the left/right ventricular function and the aorta. In addition, 3D reconstructions of the left atrium and the pulmonary vein ostia were generated. The image quality was classified as: (1) good; (2) acceptable; or (3) not appropriate (for each pulmonay vein ostium). If it was not possible to visualize the right-sided or left-sided PVs at all this was noted as well. The variations of the PV anatomy are summarized in Table 2. A detailed analysis of the 3D TEE findings concerning the left atrial anatomy has been published elsewhere^[27].

No other imaging techniques (MDCT or MRI) were used before or after the ablation procedures routinely.

Ablation procedure

The ablation strategy was depending on the type of AF.

In patients with paroxysmal AF, two strategies were used. In some patients with paroxysmal AF, a cicumferential pulmonary vein ablation was performed in combination with a potential-guided segmental approach in order to achieve complete pulmonary vein isolation [group A1; CARTO system (Biosense Webster, Diamond Bar, CA, United States)]. In most of the patients with paroxysmal AF, the cryoballoon technique (Medtronic, Minneapolis, MN, United States) was used (group A2). We refrained from using the cryoballoon technique if any variations of the pulmonary veins were detected by 3D TEE (*e.g.*, common ostium, accessory pulmonary vein). In patients with persistent AF, a circumferential pulmonary vein ablation was performed in combination with a

potential-guided segmental approach to achieve complete pulmonary vein isolation (group B). Furthermore, a linear lesion was created at the roof of the left atrium in some patients. In addition, catheter ablation of the mitral isthmus was performed in selected cases [CARTO system (Biosense Webster)]. The ablation strategies have been described in detail in previous publications^[20,27].

In addition, catheter ablation of the right atrial isthmus was performed in patients with inducible or clinically documented episodes of typical atrial flutter. The completeness of the right atrial isthmus lines was confirmed by differential pacing maneuvers in all cases.

Follow-up

After hospital discharge, patients were seen regularly on an outpatient basis. One month after the procedure, a physical examination, a resting electrocardiogram (ECG) and a transthoracic echocardiogram were performed. The patients were questioned whether there was any evidence for an arrhythmia recurrence. In addition, a long-term ECG recording (24-h) was performed.

Three months after the ablation procedure, the patients were re-examined in the same way except for the fact that a 7-d Holter monitoring was performed and that each patient underwent a repeat 3D TEE to rule out a pulmonary vein stenosis. Then, the patients were seen at 3-mo intervals if asymptomatic. If there was an arrhythmia recurrence or other problems occurred, the further follow-up and future strategy (*e.g.*, medical therapy, electrical cardioversion, repeat ablation procedure) were planned on an individual basis.

Twelve months, twenty-four and fourty-eight months after the ablation procedure another 7-d Holter monitoring was performed (or the results of repeated 24-h recordings obtained by the referring physicians were reviewed). A blanking period of 3 mo was employed after



| Table 2 Left atrial anatomy | |
|--|---------|
| | Total |
| Common PV ostium ^{1,2} (left PVs/right PVs) | 2 (1/1) |
| Accessory PVs ^{1,2} (left PVs/right PVs) | 1(0/1) |
| Early PV branching ² | 3 |
| LSPV | 0 |
| LIPV | 0 |
| RSPV | 2 |
| RIPV | 1 |
| Extremely short distance between the LAA and the LSPV ¹ | 3 |
| Very prominent left atrial appendage ¹ | 2 |

¹3D TEE; ²Invasive PV angiography. LAA: Left atrial appendage; LIPV: Left inferior pulmonary vein; LSPV: Left superior pulmonary vein; PV(s): Pulmonary vein(s); RIPV: Right inferior pulmonary vein; RSPV: Right superior pulmonary vein.

ablation when evaluating the follow-up results.

Oral anticoagulation was continued for at least 3 mo after the procedure in all patients and was discontinued only in patients with a CHADS2 score \leq 1 thereafter. Since October 2010 the CHADS2-VASc score was used for risk assessment and oral anticoagulation was only discontinued in patients with a CHADS2-VASc score \leq 1 three months after the ablation procedure (vitamin K antagonist/novel oral anticoagulants). During the first three months after catheter ablation the patients received the same antiarrhythmic medication as prior to the ablation procedure. If there was no evidence for an arrhythmia recurrence all antiarrhythmic drugs were discontinued thereafter except for beta-blockers.

Statistical analysis

Clinical characteristics of the three study groups were compared at baseline to discover potential sources of bias. All parameters with a normal distribution are given as mean (± 1 SD). Age, left ventricular ejection fraction, total procedure time, fluoroscopy dosage and follow-up duration were compared using an one-way ANOVA. All other parameters (underlying cardiac disease, gender) were analysed using the χ^2 test. The χ^2 test was also used for analysing the clinical endpoints (arrhythmia recurrence rate at 48-mo follow-up). Significance was accepted if the *P* value was ≤ 0.05 . The statistical package of JMP (Version 3.2.6, SAS Institute, Cary, NC, United States) was used for data analysis. The data evaluation was reviewed by an expert in biostatistics of our institution.

RESULTS

The study cohort consistent of fifty patients who were enrolled between October 2007 and May 2011. They had recurrent episodes of persistent or paroxysmal AF. Catheter ablation was performed in these patients after prior 3D TEE data acquisition. In all patients, this was the first AF ablation procedure. Catheter ablation of AF could be carried out as intended in all of them.

Ablation strategy

In some patients with paroxysmal AF a circumferential pulmonary vein ablation in combination with a potentialguided segmental approach was carried out [group A1: 11 patients; Carto system (Biosense Webster)].

In the remaining 19 patients with paroxysmal AF, the cryoballoon technique was used (group A2; Medtronic). In all of them, a 28-mm cryoballoon was chosen at the beginning of the procedure. In 4 patients, a second cryoballoon (23 mm; n = 1; poorly accessible right inferior pulmonary vein) or a standard cryoablation catheter (Freezor Max, Medtronic; n = 3; rather large left-sided PVs as identified by 3D TEE) had to be used to achieve complete isolation of the PVs.

In all twenty patients with persistent AF, a circumferential pulmonary vein ablation in combination with a potential-guided segmental approach was the standard strategy (group B). Moreover, linear ablation across the left atrial roof was carried out in 7 patients with persistent AF. A mitral isthmus line was created in two patients in group B.

Additionally, catheter ablation of the cavotricuspid isthmus was carried out in 5 patients in group A (A1: 4 patients, A2: 1 patient) and in 2 patients in group B.

Procedural results

The procedural results were published elsewhere^[27]. In brief, a circumferential pulmonary vein ablation was carried out in all patients in group A1. This was combined with a potential-guided segmental approach if necessary. This resulted in the complete isolation of all 4 PVs in all patients in group A1.

In group A2, all cryoablation procedures could be completed successfully using this technique (mean number of successfully isolated PVs per patient: 3.9 (SD \pm 0.7 PVs).

The circumferential ablation strategy encircling the lateral and the septal PVs could be carried out successfully in all patients in group B [sometimes in combination with with a potential-guided segmental approach (12 out of 20 patients)]. This resulted in complete isolation of a mean number of 3.8 PVs/patient [(SD \pm 0.9 PVs); group B]. A complete linear lesion across the left atrial roof could be created in 7 patients in group B (7/7 patients). In addition, a continuous mitral isthmus line was achieved in two patients (10%) in this group B.

Successful ablation of the cavotricuspid isthmus was carried out in a total of 7 patients (group A1: 4 patients, group A2: 1 patient, group B: 2 patients).

In both groups, no major complications (*e.g.*, neurologic disorders, significant pericardial effusion, PV stenosis \geq 70%, periprocedural death) were observed during the procedure.

Clinical outcomes

In group A, the mean follow-up duration was 1526 d (SD \pm 423 d). In group B, the mean follow-up duration was 1697 d (SD \pm 208 d; *P* = 0.1). Thus, the mean overall



| Table 3 Long-term follow-up data | | | | | | |
|---|---------|----------|----------|---------|---------|------|
| | Group A | Group A1 | Group A2 | Group B | Total | Р |
| Midterm follow-up (12 mo) | 26/30 | 10/11 | 16/19 | 15/20 | 41/50 | 0.82 |
| No. of patients without any arrhythmia recurrence | (86.7%) | (90.6%) | (84.2%) | (75.0%) | (82.0%) | |
| Long-term follow-up (4 yr) | 22/30 | 8/11 | 14/19 | 12/20 | 34/50 | 0.62 |
| No. of patients without any arrhythmia recurrence | (73.3%) | (72.7%) | (73.7%) | (60.0%) | (68.0%) | |

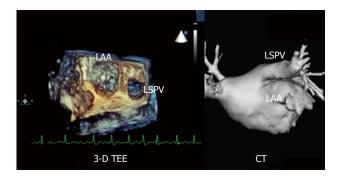

Figure 1 Three-dimensional transesophageal echocardiography-reconstruction providing an overview over the left atrial anatomy. LSPV: Left superior pulmonary vein; LAA: Left atrial appendage; CT: Computed tomography; 3-D TEE: Three-dimensional transesophageal echocardiography.

follow-up duration was 1595 d (SD \pm 360 d) (Table 3).

At 4-year follow-up, 73.3% of the study population in group A [22/30; A1: 72.7% (8/11)/A2: 73.7% (14/19)] and 60.0% of the study population in group B (12/20) were free from atrial tachyarrhythmias (P = 0.62). Thus, the overall rate of freedom from arrhythmia recurrences was 68.0% (no more atrial tachyarrhythmias in 34 out of 50 patients).

Four years after the procedure, 39/50 patients (78%) were clinically asymptomatic.

No major complications were observed within a follow-up period of 48 mo. Minor complications were observed in 10 patients (group: A1/A2/B: 3/2/5 patients; groin hematoma: 3 patients, pulmonary vein stenosis 30%: 1 patient, noninfectious pericarditis: 3 patients, minor pericardial effusion: 1 patient, hyperthyroidism; 1 patient, residual defect of the atrial septum; 1 patient).

In patients with recurrent atrial tachyarrhythmias, 7-d Holter monitoring demonstrated recurrent episodes of paroxysmal AF in 12 patients [group A: 9 patients (A1: 7/A2: 2); group B: 3 patients] and persistent AF in 4 patients [group A: 2 patients (A1: 1/A2: 1); group B: 2 patients]. No modification of the antiarrhythmic drug regimen and no redo procedure was necessary in 5 patients (group A1/A2/B: 1/1/3 patients) with recurrent atrial arrhythmias because they were almost free of symptoms. In 4 patients (group A1/A2/B: 1/0/3) relief of symptoms could be achieved by changing the antiarrhythmic drug regimen or an electrical cardioversion. In seven symptomatic patients a repeat ablation was necessary (group A1/A2/B: 1/4/2 patients).

Cardiac imaging

A 3D transesophageal echocardiography was carried out

in all 50 patients. All pulmonary veins could be visualized in 42/50 patients (84%; group A1/A2/B: 8/16/18 patients). In 8 patients (group A1/A2/B: 3/3/2), the right PVs could not be evaluated (RSPV: 0 patients; RIPV: 2 patients; RSPV+RIPV: 6 patients). The left-sided PVs could not be evaluated in 5/50 patients (group A1/A2/B: 3/0/2 patients). In all of these patients, both left-sided PVs could not be evaluated (Figures 1 and 2).

Some variations of the left atrial morphology were revealed (such as a right-sided accessory pulmonary vein or a common ostium of the left-sided or the rightsided PVs) (Table 2).

Based on the detailed knowledge of the individual left atrial anatomy the ablation strategy could be modified appropriately if necessary^[27]. Threreby, major complications were avoided.

DISCUSSION

Catheter ablation is an important therapeutic tool in patients with recurrent symptomatic episodes of paroxysmal or persistent AF. This technique is effective in restoring and maintaining sinus rhythm even if antiarrhythmic drugs have failed or should be avoided. However, these ablation procedures are quite challenging. This is due to the fact that there are a lot of variations concerning the pulmonary vein and left atrial anatomy. 3D TEE provides detailed insights into the pulmonary vein anatomy of individual patients. In contrast to MDCT or MRI it is not associated with problems such as radiation exposure or impaired image quality if AF with rapid atrioventricular nodal conduction is present^[27].

The study was performed to evaluate whether catheter ablation of atrial fibrillation facilitated by preprocedural 3D TEE is associated with a favourable long-term outcome.

Main results

The ablation procedures could be performed successfully in all patients in both groups after prior pulmonary vein imaging using 3D transesophageal echocardiography.

During a follow-up duration fo 4 years, 73.3% of patients in group A (22/30) remained free from recurrent atrial tachyarrhythmias. In group B, 60.0% of patients (12/20, P = 0.62) remained free from an arrhythmia recurrence during a follow-up duration of 4 years. Thus, the overall rate of patients free from an arrhythmia recurrence was 68% at 4-year follow-up. No major complications were observed in both groups during long-term follow-up.

The data provided by our study shows that radio-



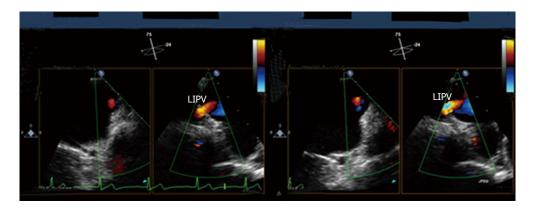

Figure 2 Three-dimensional transesophageal echocardiography performed 3 years after catheter ablation of atrial fibrillation. Slightly increased flow velocity in the left inferior pulmonary vein (LIPV) ostium indicating a minor pulmonary vein stenosis [pulmonary vein diameter at 3-year follow-up: 2.1 mm (compared to 2.6 mm at baseline)].

frequency catheter ablation as well as cryoablation of AF can be performed effectively and safely after preprocedural 3D TEE imaging. Pulmonary vein imaging prior to an ablation procedure using 3D TEE is associated with favourable long-term follow-up results concerning safety as well as efficacy of the procedures. Transesophageal echocardiography is recommended prior to catheter ablation of AF anyway (to rule out left atrial thrombus formation). Therefore, a 3D transesophageal echocardiography does not result in additional discomfort for the patient or additional cost. Furthermore, it is less timeconsuming than performing an additional MDCT or MRI.

Limitations

This is the long-term follow-up data of a feasibility study analysing our initial experience with AF ablation procedures facilitated by pre-procedural 3D TEE imaging. The target of our present study was to evaluate the usefulness of 3D TEE for LA visualization prior to an ablation procedure and to show that it is associated with a favourable outcome after catheter ablation of AF. The study was not designed to prove that this technique is equivalent to or superior to other imaging techniques (MDCT/MRI). Therefore, no comparison to MDCT or MRI data is provided.

Furthermore, this study was not designed to prove that pulmonary vein imaging (3D TEE, MDCT or MRI) does significantly improve the long-term outcome in comparison to patients not undergoing preprocedural PV imaging in a propective randomized way.

Moreover, there are some technical limitations of 3D transesophageal echocardiography: First, the right pulmonary veins are sometimes difficult to visualize. Second, the 3D TEE images can only be displayed in a synchronized way during the ablation procedure and no direct image fusion with the geometry created with a 3D mapping system [Navx/Ensite (St. Jude Medical, Saint Paul, MN, United States) or CARTO (Biosense Webster)] is available so far.

In conclusion, Catheter ablation of AF can be performed with favourable results with regard to the

success rate as well as to the complication rate based on prior 3D TEE imaging. Three-dimensional TEE-models provide a good overview over the left atrial anatomy, thereby facilitating the procedure. Typical problems (such as atypical PV anatomy, variable relationship between the left atrial appendage and the left superior pulmonary vein) can be revealed. Then, the ablation strategy can be modified and complications can be avoided.

The results of our study demonstrate that pulmonary vein imaging prior to catheter ablation of AF is associated with a favourable long-term outcome with regard to a relatively high success rate and a very low complication rate. However, large randomized studies are needed to prove that this approch is superior to standard ablation procedures (either using 3D MRI-/MDCT reconstructions or no preprocedural imaging) with regard to various outcome parameters (*e.g.,* success and complication rates, procedure duration, radiation exposure).

COMMENTS

Background

Catheter ablation is an important therapeutic tool in patients with symptomatic atrial fibrillation (AF). However, these ablation procedures are quite challenging. This is due to the fact that there are a lot of variations concerning the pulmonary vein and left atrial anatomy. Three-dimensional transesophageal echocardiography (3D TEE) might be useful for analysing the individual left atrial morphology prior to an ablation procedure.

Research frontiers

However, it is a matter of discussion whether the use of this technique is associated with a favourable long-term outcome with regard to the safety and efficacy of the procedures.

Innovations and breakthroughs

A 3D TEE was performed successfully before the ablation procedure in all patients. All four pulmonary veins could be visualized in 84% of patients. The image quality was excellent in the majority of patients. Several pitfalls of the pulmonary vein morphology could be revealed (*e.g.*, accessory pulmonary veins, common pulmonary vein ostia, variable relationship between the left atrial appendage and the left superior pulmonary vein). All ablation procedures could be performed as planned. At 48-mo follow-up, 68.0% of all patients remained free from atrial tachyarrhythmias (group A1: 72.7%, group A2: 73.7%, group B: 60.0%). There was no major complications.



Applications

The results of the study demonstrate that 3D TEE allows detailed insights into the left atrial anatomy. Catheter ablation of AF can be performed safely based on prior 3D TEE imaging.

Terminology

Catheter ablation: Therapeutic option for the treatment of cardiac arrhythmias (catheter-based); atrial fibrillation: Atrial arrhythmia with a disorganized activation sequence.

Peer-review

This is an interesting article. The authors have provided us with a semi-invasive method (first line or complementary) for monitoring the procedure during catheter ablation of paroxysmal and persistent AF.

REFERENCES

- Kettering K, Al-Ghobainy R, Wehrmann M, Vonthein R, Mewis C. Atrial linear lesions: feasibility using cryoablation. *Pacing Clin Electrophysiol* 2006; 29: 283-289 [PMID: 16606396 DOI: 10.1111/ j.1540-8159.2006.00335.x]
- 2 Oral H, Knight BP, Ozaydin M, Chugh A, Lai SW, Scharf C, Hassan S, Greenstein R, Han JD, Pelosi F, Strickberger SA, Morady F. Segmental ostial ablation to isolate the pulmonary veins during atrial fibrillation: feasibility and mechanistic insights. *Circulation* 2002; **106**: 1256-1262 [PMID: 12208802 DOI: 10.1161/01. CIR.0000027821.55835.00]
- 3 Haïssaguerre M, Shah DC, Jaïs P, Hocini M, Yamane T, Deisenhofer I, Garrigue S, Clémenty J. Mapping-guided ablation of pulmonary veins to cure atrial fibrillation. *Am J Cardiol* 2000; 86: 9K-19K [PMID: 11084094 DOI: 10.1016/S0002-9149(00)01186-3]
- 4 Gerstenfeld EP, Guerra P, Sparks PB, Hattori K, Lesh MD. Clinical outcome after radiofrequency catheter ablation of focal atrial fibrillation triggers. *J Cardiovasc Electrophysiol* 2001; 12: 900-908 [PMID: 11513440 DOI: 10.1046/j.1540-8167.2001.00900.x]
- 5 Marrouche NF, Dresing T, Cole C, Bash D, Saad E, Balaban K, Pavia SV, Schweikert R, Saliba W, Abdul-Karim A, Pisano E, Fanelli R, Tchou P, Natale A. Circular mapping and ablation of the pulmonary vein for treatment of atrial fibrillation: impact of different catheter technologies. J Am Coll Cardiol 2002; 40: 464-474 [PMID: 12142112 DOI: 10.1016/S0735-1097(02)01972-1]
- 6 Swartz J, Pellersels G, Silvers J, Patten L, Cervantez D: A catheterbased curative approach to atrial fibrillation in humans. *Circulation* 1994; 90: I-335 (abstract)
- 7 Haïssaguerre M, Jaïs P, Shah DC, Gencel L, Pradeau V, Garrigues S, Chouairi S, Hocini M, Le Métayer P, Roudaut R, Clémenty J. Right and left atrial radiofrequency catheter therapy of paroxysmal atrial fibrillation. *J Cardiovasc Electrophysiol* 1996; 7: 1132-1144 [PMID: 8985802 DOI: 10.1111/j.1540-8167.1996.tb00492.x]
- 8 Ernst S, Schlüter M, Ouyang F, Khanedani A, Cappato R, Hebe J, Volkmer M, Antz M, Kuck KH. Modification of the substrate for maintenance of idiopathic human atrial fibrillation: efficacy of radiofrequency ablation using nonfluoroscopic catheter guidance. *Circulation* 1999; **100**: 2085-2092 [PMID: 10562265 DOI: 10. 1161/01.CIR.100.20.2085]
- 9 Jaïs P, Hocini M, Hsu LF, Sanders P, Scavee C, Weerasooriya R, Macle L, Raybaud F, Garrigue S, Shah DC, Le Metayer P, Clémenty J, Haïssaguerre M. Technique and results of linear ablation at the mitral isthmus. *Circulation* 2004; **110**: 2996-3002 [PMID: 15520313 DOI: 10.1161/01.CIR.0000146917.75041.58]
- 10 Oral H, Chugh A, Lemola K, Cheung P, Hall B, Good E, Han J, Tamirisa K, Bogun F, Pelosi F, Morady F. Noninducibility of atrial fibrillation as an end point of left atrial circumferential ablation for paroxysmal atrial fibrillation: a randomized study. *Circulation* 2004; **110**: 2797-2801 [PMID: 15505091 DOI: 10.1161/01.CIR. 0000146786.87037.26]
- 11 **Avitall B**, Helms RW, Koblish JB, Sieben W, Kotov AV, Gupta GN. The creation of linear contiguous lesions in the atria with an

expandable loop catheter. *J Am Coll Cardiol* 1999; **33**: 972-984 [PMID: 10091824 DOI: 10.1016/S0735-1097(98)00686-X]

- 12 Mitchell MA, McRury ID, Haines DE. Linear atrial ablations in a canine model of chronic atrial fibrillation: morphological and electrophysiological observations. *Circulation* 1998; 97: 1176-1185 [PMID: 9537344 DOI: 10.1161/01.CIR.97.12.1176]
- 13 Schwartzman D, Kuck KH. Anatomy-guided linear atrial lesions for radiofrequency catheter ablation of atrial fibrillation. *Pacing Clin Electrophysiol* 1998; 21: 1959-1978 [PMID: 9793093 DOI: 10.1111/j.1540-8159.1998.tb00016.x]
- 14 Ouyang F, Bänsch D, Ernst S, Schaumann A, Hachiya H, Chen M, Chun J, Falk P, Khanedani A, Antz M, Kuck KH. Complete isolation of left atrium surrounding the pulmonary veins: new insights from the double-Lasso technique in paroxysmal atrial fibrillation. *Circulation* 2004; **110**: 2090-2096 [PMID: 15466640 DOI: 10.1161/01.CIR.0000144459.37455.EE]
- 15 Ouyang F, Antz M, Ernst S, Hachiya H, Mavrakis H, Deger FT, Schaumann A, Chun J, Falk P, Hennig D, Liu X, Bänsch D, Kuck KH. Recovered pulmonary vein conduction as a dominant factor for recurrent atrial tachyarrhythmias after complete circular isolation of the pulmonary veins: lessons from double Lasso technique. *Circulation* 2005; **111**: 127-135 [PMID: 15623542 DOI: 10.1161/01.CIR.0000151289.73085.36]
- 16 Ouyang F, Ernst S, Chun J, Bänsch D, Li Y, Schaumann A, Mavrakis H, Liu X, Deger FT, Schmidt B, Xue Y, Cao J, Hennig D, Huang H, Kuck KH, Antz M. Electrophysiological findings during ablation of persistent atrial fibrillation with electroanatomic mapping and double Lasso catheter technique. *Circulation* 2005; 112: 3038-3048 [PMID: 16275866 DOI: 10.1161/CIRCULATIO NAHA.105.561183]
- 17 Kettering K, Greil GF, Fenchel M, Kramer U, Weig HJ, Busch M, Miller S, Sieverding L, Laszlo R, Schreieck J. Catheter ablation of atrial fibrillation using the Navx-/Ensite-system and a CT-/MRIguided approach. *Clin Res Cardiol* 2009; **98**: 285-296 [PMID: 19283334 DOI: 10.1007/s00392-009-0001-9]
- 18 Kettering K, Greil GF, Busch M, Miller S, Sieverding L, Schreieck J. Catheter ablation of atrial fibrillation: ongoing atrial fibrillation inside a single pulmonary vein after successful electrical disconnection and restoration of sinus rhythm in both atria. *Clin Res Cardiol* 2006; **95**: 663-667 [PMID: 16998744 DOI: 10.1007/ s00392-006-0437-0]
- 19 Kettering K, Weig HJ, Busch M, Laszlo R, Schreieck J. Segmental pulmonary vein ablation: success rates with and without exclusion of areas adjacent to the esophagus. *Pacing Clin Electrophysiol* 2008; **31**: 652-659 [PMID: 18507536 DOI: 10.1111/j.1540-8159. 2008.01067.x]
- 20 Kettering K, Weig HJ, Busch M, Schneider KM, Eick C, Weretka S, Laszlo R, Gawaz M, Schreieck J. Catheter ablation of persistent atrial fibrillation: anatomically based circumferential pulmonary vein ablation in combination with a potential-guided segmental approach to achieve complete pulmonary vein isolation. *J Interv Card Electrophysiol* 2011; **30**: 63-72 [PMID: 21253841 DOI: 10.1007/s10840-010-9533-1]
- 21 Neumann T, Vogt J, Schumacher B, Dorszewski A, Kuniss M, Neuser H, Kurzidim K, Berkowitsch A, Koller M, Heintze J, Scholz U, Wetzel U, Schneider MA, Horstkotte D, Hamm CW, Pitschner HF. Circumferential pulmonary vein isolation with the cryoballoon technique results from a prospective 3-center study. *J Am Coll Cardiol* 2008; **52**: 273-278 [PMID: 18634982 DOI: 10.1016/j.jacc.2008.04.021]
- 22 Kettering K, Gramley F, von Bardeleben S: Catheter ablation of AF: three-dimensional TEE replaces other imaging techniques for pulmonary vein visualization prior to an ablation procedure long-term follow-up results. *Eur Heart Journal* 2012; **32** (abstract supplement): 229
- 23 **Kettering K**, Gramley F: Catheter ablation of atrial fibrillation: three-dimensional transesophageal echocardiography provides an excellent overview over the pulmonary vein anatomy prior to an ablation procedure - long-term follow-up results. *Circulation*

(abstract supplement) 2012: 13347

- 24 **Kühl H**. Left ventricular function. In: Buck T, Franke A, Monaghan M, editors: Three-dimensional echocardiography, 1st ed. Berlin: Springer, 2011: 68-69 [DOI: 10.1007/978-3-642-11179-2_4]
- 25 Kühl H, Franke A, Buck T. Monitoring and guiding cardiac interventions and surgery. In: Buck T, Franke A, Monaghan M, editors: Three-dimensional echocardiography, 1st ed. Berlin: Springer, 2011: 262-263 [DOI: 10.1007/978-3-642-11179-2_13]
- 26 Neumann T, Kuniss M. Balloon-based cryoablation of atrial fibrillation. In: Bredikis A, Wilber D, editors: Cryoablation of cardiac arrhythmias, 1st ed. Philadelphia: Elsevier Saunders, 2011: 176-177 [DOI: 10.1016/B978-1-4377-1615-3.00015-0]
- 27 **Kettering K**, Gramley F, Bardeleben S. Catheter ablation of atrial fibrillation: three-dimensional transesophageal echocardiography provides an excellent overview over the pulmonary vein anatomy. *Cardiology and Angiology* 2017; In press

P- Reviewer: Letsas K, Said SAM S- Editor: Kong JX L- Editor: A E- Editor: Li D







Published by Baishideng Publishing Group Inc

7901 Stoneridge Drive, Suite 501, Pleasanton, CA 94588, USA Telephone: +1-925-223-8242 Fax: +1-925-223-8243 E-mail: bpgoffice@wjgnet.com Help Desk: http://www.f6publishing.com/helpdesk http://www.wjgnet.com

